Developmental Internal Rotation - Femoral and Obturator Nerves

**INTERNAL ROTATION
OF LOWER LIMB
DURING DEVELOPMENT**



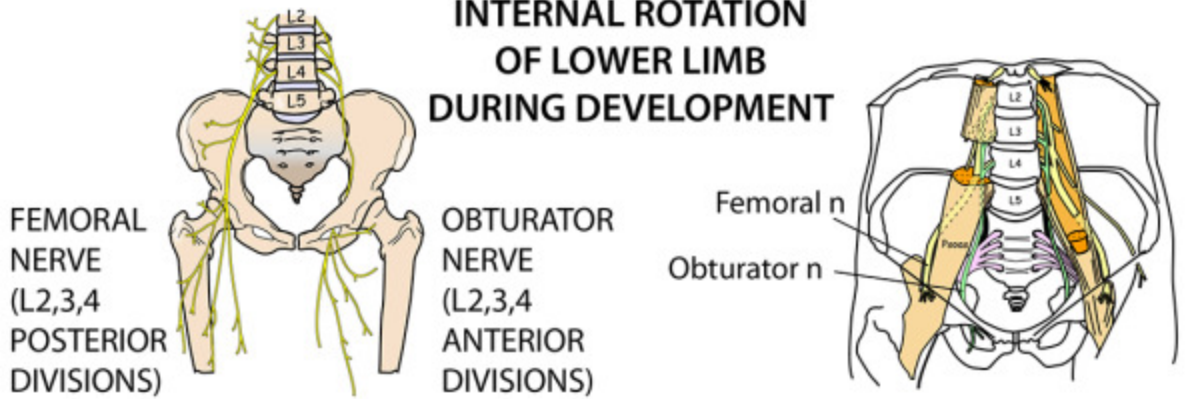

DERMATOME & MYOTOME PATTERNS IN DEVELOPING LIMB BUDS

